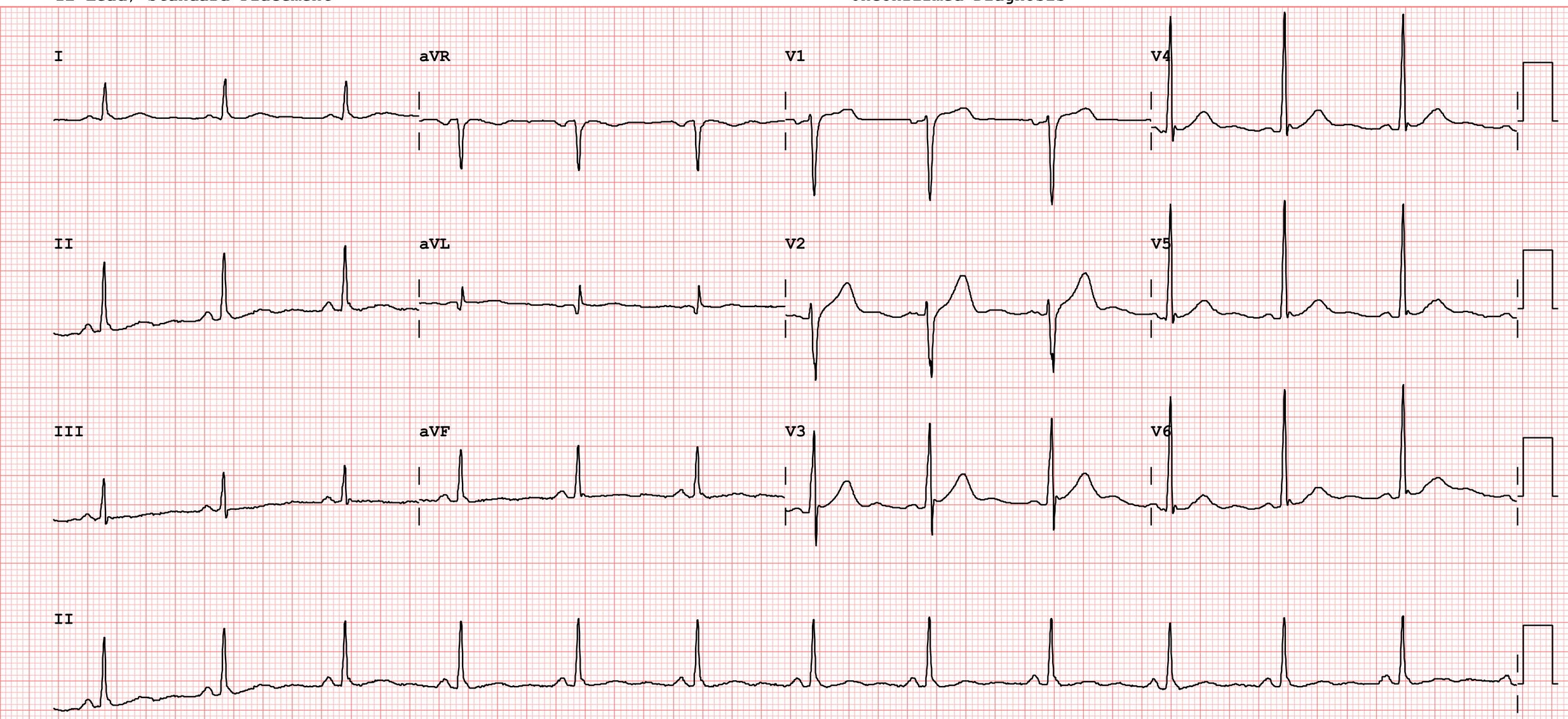
DEVASANI CHANDRASHEKAR 07/12/2020 11:25:10

40 Years Male SRINIVASA HEART CENTRE,HNK,WGL.

Rate	74	. SINUS RHYTHM	normal P axis, V-rate 50- 99
RR	811	. PROBABLE LEFT ATRIAL ENLARGEMENT	P >50mS, <-0.10mV V1
PR	139	. BORDERLINE T ABNORMALITIES, INFERIOR LEADS	T flat/neg, II III aVF
QRSD	77	. BASELINE WANDER IN LEAD(S) III	
QT	372		
QTcB	413		
QTcF	399		
--AXIS--			
P	54		
QRS	56		
T	26		

- BORDERLINE ECG -

12 Lead; Standard Placement Unconfirmed Diagnosis



Device: Speed: 25 mm/sec Limb: 10 mm/mV Chest: 10.0 mm/mV F 60~ 0.15-150 Hz 100B CL P?